

A Case of Concurrent Acute Macular Neuroretinopathy and Paracentral Acute Middle Maculopathy Following Pfizer-BioNTech COVID-19 Vaccination

D Jale Menteş*, Serhad Nalçacı**, Cumali Değirmenci**

*Private Clinic, İzmir, Türkiye

**Ege University Faculty of Medicine, Department of Ophthalmology, İzmir, Türkiye

Abstract

We present a 65-year-old woman who developed sudden and severe vision loss in her left eye one day after the administration of the second dose of COVID vaccine. The best corrected visual acuity in this eye was 1/10. Diffuse paracentral acute middle maculopathy was detected on spectral domain optical coherence tomography (OCT). OCT angiography images revealed concurrent vascular flow defects consistent with acute macular neuroretinopathy in the deep retinal capillary plexus and choriocapillaris layers. At the end of the six-month follow-up, there was no improvement in visual acuity, and atrophy and thinning developed in all layers of the retina.

Keywords: Acute macular neuroretinopathy, optical coherence tomography angiography, paracentral acute middle maculopathy, Pfizer-BioNTech COVID-19 vaccine, spectral domain optical coherence tomography

Cite this article as: Menteş J, Nalçacı S, Değirmenci C. A Case of Concurrent Acute Macular Neuroretinopathy and Paracentral Acute Middle Maculopathy Following Pfizer-BioNTechCOVID-19Vaccination. Turk J Ophthalmol 2023;53:186-191

Address for Correspondence: Serhad Nalçacı, Ege University Faculty of Medicine, Department of Ophthalmology, İzmir, Türkiye E-mail: serhadnalcaci@hotmail.com ORCID-ID: orcid.org/0000-0002-0401-9492 Received: 02.09.2022 Accepted: 23.02.2023

DOI: 10.4274/tjo.galenos.2023.65118

Introduction

Since December 2019, severe acute respiratory syndrome coronavirus 2 (SARS-CoV-2), which caused the coronavirus disease (COVID-19) pandemic, has caused many deaths and serious morbidity worldwide. In the last months of 2020, the US Food and Drug Administration (FDA) issued emergency use permits for some vaccines, and accelerated vaccine campaigns were launched in many countries. Following the widespread administration of COVID-19 vaccines produced using different technologies, reports also emerged of various vaccine-related systemic and ocular adverse effects.^{1,2,3,4}

There are a few cases in the literature related to the retinal complications of vaccines. Among these, cases of acute macular neuroretinopathy (AMN), paracentral acute middle maculopathy (PAMM), and retinal artery and vein occlusions are most common, and most occurred after the administration of inactivated virus and adenovirus-vector COVID-19 vaccines, with fewer cases observed in association with messenger RNA (mRNA) vaccines.^{1,2,3,4,5,6,7,8}

First described as a variant of AMN (type I AMN) by Sarraf et al.⁹ in 2013, PAMM is a retinal finding characterized by suddenonset paracentral scotomas and a focal or diffuse hyperreflective band-like lesion in the inner nuclear layer (INL) and inner plexiform layer (IPL) above the outer plexiform layer (OPL) on spectral domain optical coherence tomography (SD-OCT). Although it may be idiopathic, it has often been reported to develop secondary to retinal vascular diseases such as diabetic and hypertensive retinopathy, retinal artery and vein occlusion, or a systemic disease, and ischemia in the middle and/or deep retinal capillary plexus has been implicated in its pathogenesis.^{9,10,11,12}

©Copyright 2023 by the Turkish Ophthalmological Association / Turkish Journal of Ophthalmology published by Galenos Publishing House. Licensed by Creative Commons Attribution-NonCommercial (CC BY-NC-ND) 4.0 International License. To the best of our knowledge, this article is the first published report of a case of AMN and concomitant PAMM presenting with sudden and severe vision loss and in one eye immediately after Pfizer-BioNTech COVID-19 vaccination, with multimodal imaging features including optical coherence tomography angiography (OCTA).

Case Report

A 65-year-old female medical doctor presented with complaints of sudden-onset central vision loss and blotchy vision in her left eye starting 4 hours earlier. The patient reported receiving a second dose of the Pfizer-BioNTech vaccine the day before, the first dose of Pfizer-BioNTech vaccine 3 months before this vaccine, and two Synovac vaccines 6 and 8 months earlier. She had a history of drug-controlled diabetes mellitus, stage 1 hypertension, stage 1 chronic kidney disease, alcohol drinking habit, and low water intake.

Her best corrected visual acuity (BCVA) was 10/10 in the right eye and 1/10 in the left eye (with head movement), and intraocular pressure (IOP) was 12 mmHg in both eyes. On slit-lamp examination, the anterior segment and fundus of both eyes appeared normal.

On infrared (IR) imaging of the left eye, there was a lobular-appearing hyporeflective lesion in the parafoveal area that covered the entire macula (Figure 1A). Short-wavelength (488 nm) blue fundus autofluorescence (FAF) imaging also revealed lobular, markedly hypoautofluorescent areas in the left eve corresponding to the lesion area in IR images (Figure 1B). On fluorescein angiography (FA), all phases and filling times were normal in the left eve (Figure 1C, D). On SD-OCT of the left eye, a diffuse band of hyperreflectivity and thickening in the INL and IPL above the OPL was detected in the parafoveal area and was more pronounced on the nasal side. A band of hyporeflectivity and granular appearance were also detected just below these areas in the outer nuclear layer (ONL), external limiting membrane (ELM), and ellipsoid zone (EZ). In the INL, 1-2 small intraretinal cysts were observed (Figure 1E). In the en face OCTA images, the foveal avascular zone in the left eye was noted to be irregular and slightly enlarged (Figure 1F) and there were concurrent marked vascular flow defects in the deep retinal capillary plexus and choriocapillaris (Figure 2A, B). The areas of flow defect were consistent with the lesion areas seen in IR and FAF. In addition, there was a marked decrease in vascular density and increased retinal thickness in the deep retinal capillary plexus in the parafoveal region on OCTA (Figure 2C).

Although IR, FAF, FA, OCT, and en face OCTA imaging in the right eye (Figure 3A, B, C, D, E, F) were completely normal, small vascular flow defects were observed in the deep retinal capillary plexus on OCTA, while no flow defects were detected in the coriocapillaris and vascular density was found to be normal in the deep retinal layers (Figure 4A, B, C).

The presumed diagnosis for the left eye was diffuse PAMM with microvascular obstructions in the capillary beds of the deep retinal layers and choriocapillaris associated with the Pfizer-BioNTech vaccine. Treatment was initiated with an IOPlowering agent (timolol-dorzolamide combination eve drops twice daily; Tomec drops, Abdi İbrahim Pharmaceuticals, Istanbul, Turkey), an antiaggregant (acetylsalicylic acid 100 mg/day; Coraspin tablet, Bayer Türk Chemical Co., Istanbul, Turkey), a vasodilator (pentoxifylline 400 mg twice daily; Trental tablet, Sanofi Health Products Ltd. Sti., Istanbul, Turkey), a corticosteroid (prednisolone 32 mg/day; Prednol tablet, Mustafa Nevzat Pharmaceuticals, Istanbul, Turkey), and vitamin C (500 mg/day), and ample fluid consumption was recommended. Consultations with the infectious diseases, cardiology, hematology, nephrology, and genetics units, thrombophilia panel, hemogram and D-dimer tests, and carotid Doppler ultrasonography were requested as etiological studies. As a result of all examinations, it was determined that the patient's comorbidities were under control and she had no genetic predisposition to thrombophilia.

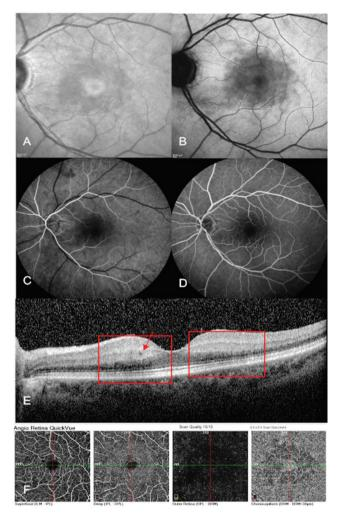

Figure 1. Left eye, initial examination. A) Infrared photography; B) fundus autofluorescence; C,D) fluorescein angiography, early and late phase; E) spectral domain optical coherence tomography showing diffuse hyperreflectivity and thickening of the inner plexiform and inner nuclear layers and hyporeflectivity and granular appearance in the outer retinal layers (red square) with a cyst in the inner nuclear layer (red arrow); F) en face optical coherence tomography angiography

The patient was followed up weekly at first and later at 15-day and 30-day intervals for 6 months.

At 6-month follow-up, BCVA was still 1/10 in the left eye, IR and FAF images were normal, collateral vessels had formed in the optic nerve head, and FA demonstrated filling of these vessels in the arterial phase, with no leakage (Figure 5A-D). In the SD-OCT examination, in addition to atrophy and thinning in all retinal layers, the hyporeflective and granular appearance in the ELM and EZ persisted in the parafoveal area (Figure 5E). On OCTA imaging, the flow defects in the choriocapillaris had resolved while those in the deep retinal capillary plexus persisted (Figure 5F, 6A, B, C).

Discussion

To the best of our knowledge, this article is the first published report of a case of AMN presenting with sudden and severe vision loss and concomitant diffuse PAMM with vascular flow defects in the deep retinal capillary plexus in one eye immediately after receiving the Pfizer-BioNTech recombinant mRNA COVID-19 vaccine, with a description of multimodal imaging features including OCTA.

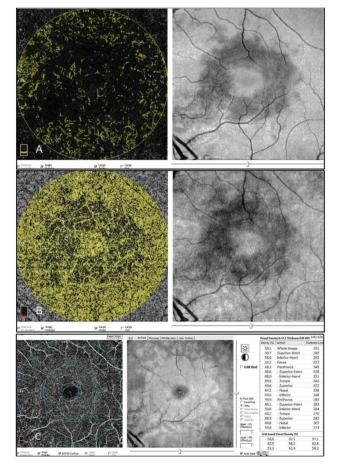

Figure 2. Left eye, optical coherence tomography angiography at initial examination. A) deep retinal capillary plexus vascular flow defects; B) choriocapillaris vascular flow defects; C) deep retinal capillary plexus vascular density changes

Although many instances of PAMM and AMN after receiving inactivated virus and adenovirus-vector COVID-19 vaccines have been documented in the literature, only one case of PAMM and two cases of AMN after the Pfizer-BioNTech COVID-19 vaccine have been described.¹⁻⁸ There is no report of AMN and PAMM developing concomitantly in the same eye. In a case of PAMM described by Ishibishi et al.,⁶ complaints occurred on day 7 after the second dose of Pfizer-BioNTech vaccine, visual acuity was perfect, the lesion was focal, and OCTA imaging was not performed. Similarly, AMN cases reported in association with the Pfizer-BioNTech vaccine appeared on days 2 and 8 after the second dose of vaccine, visual acuities were well preserved, and lesions were focal.^{1.6}

Although PAMM and AMN are regarded as two distinct clinical entities both characterized by sudden-onset paracentral

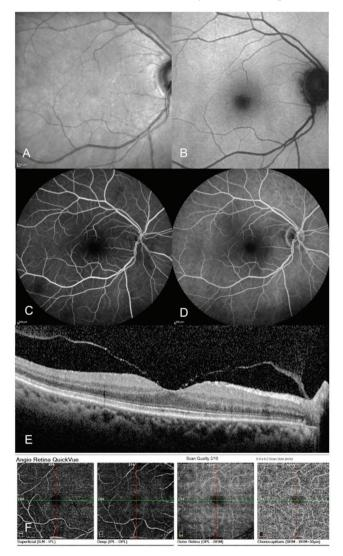

Figure 3. Right eye, initial examination. A) infrared photography; B) fundus autofluorescence; C,D) fluorescein angiography, early and late phase; E) spectral domain optical coherence tomography; F) en face optical coherence tomography angiography



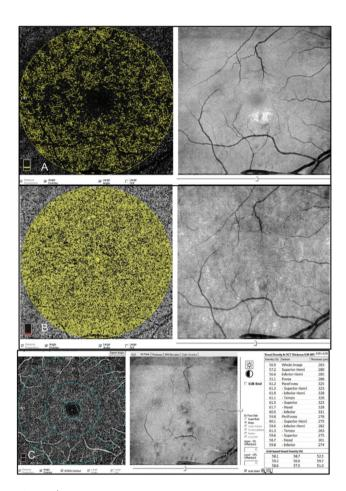

Figure 4. Right eye, optical coherence tomography angiography at initial examination. A) deep retinal capillary plexus vascular flow; B) choriocapillaris vascular flow; C) deep retinal capillary plexus vascular density

scotomas and hyporeflective paracentral lesions on IR imaging, Sarraf et al.⁹ reported in 2013 that there were actually two variants of AMN, PAMM being one of them, and they named PAMM "type I AMN." They named the other variant, in which only the outer retinal layers (i.e., the ONL and EZ) are affected, type II AMN. To date, a case of AMN and PAMM occurring simultaneously in the same eye has not been described in the literature. Therefore, we think that our case could be defined as a new variant, type III AMN (combined AMN), in addition to the type I and II AMN variants defined by Sarraf et al.⁹

Our case was accompanied by sudden and severe vision loss, and SD-OCT imaging demonstrated PAMM as a diffuse hyperreflective band appearing on both sides of the central macula. In the literature, it has been emphasized that if PAMM is diffuse, it may be a symptom of latent or reperfused central retinal artery occlusion (CRAO).^{10,12,13} However, the absence of signs consistent with CRAO on fundus examination or SD-OCT imaging, the normality of arterial filling time as well as all phases and the peripheral retina on FA, and the presence of vascular flow defects in the choriocapillaris, which has a different circulatory supply, were data that led us away from a diagnosis of latent or reperfused CRAO in our case.

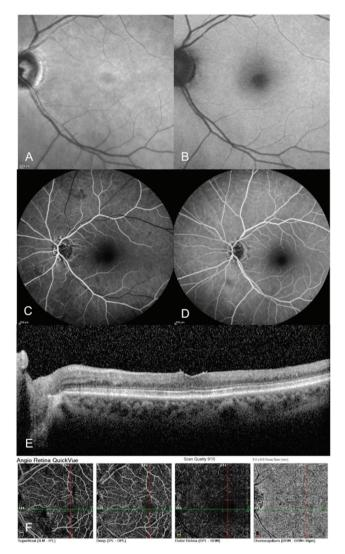

Figure 5. Left eye, 6 months later. A) infrared photography; B) fundus autofluorescence; C,D) fluorescein angiography, early and late phase; E) spectral domain optical coherence tomography; F) en face optical coherence tomography angiography

The SD-OCT images of our patient showed a hyporeflective and granular appearance in the outer retinal layers in the parafoveal region just below the PAMM lesions. Sarraf et al.⁹ reported that in PAMM (i.e., type I AMN), hyperreflectivity in the middle layers may be associated with a corresponding finding in the outer retinal layers, which they attributed to a shadowing effect. However, in our patient's 6-month SD-OCT images, the PAMM-related hyperreflectivity had resolved and the entire retina was atrophic and thinned, but the hyporeflective and granular appearance in the outer retinal layers persisted. This cannot be explained by the shadowing effect, thus leading us to believe the appearance of the outer retinal layers was a sign of disease involvement in these layers.

OCTA is a new, non-invasive, and reproducible imaging technique that enables evaluation of the vascular structures of the

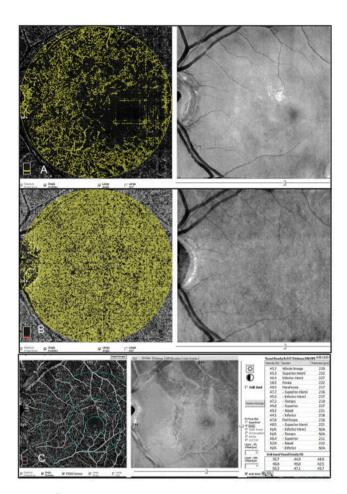

Figure 6. Left eye, optical coherence tomography angiography at 6-month follow-up. A) deep retinal capillary plexus vascular flow defects; B) choriocapillaris vascular flow defects; C) deep retinal capillary plexus vascular density changes

retina and choriocapillaris. It also aids in accurately determining the presence of local ischemia by measuring vessel density. En face OCTA imaging of our patient revealed enlargement of the foveal avascular zone and significant vascular flow defects in both the deep capillary plexus of the retina and the choriocapillaris. Concomitant flow defects in the choriocapillaris layer, which has a completely different circulatory supply than the retina, suggests a condition that affects the entire capillary vascular system. In recent years, OCTA has been used to investigate the presence and extent of flow defects in the retinal capillaries and choriocapillaris in patients with PAMM and AMN. Chu et al.¹¹ detected microvascular changes in the form of attenuated flow signals on OCTA in the middle and deep retinal capillary plexus in eyes with PAMM and in the deep retinal capillary plexus in eyes with AMN. Another study by Casalino et al.¹⁴ demonstrated defects in both the deep retinal capillary plexus and the inner choroidal vascular plexus on OCTA in eyes with AMN affecting the outer retinal layers. In their OCTA studies, Lee et al.¹⁵ and Hwang and Sen16 observed concurrent vascular flow defects in both the deep retinal capillary plexus and the choriocapillaris in OCTA images of AMN patients exhibiting outer retinal

layer involvement on SD-OCT. Based on these findings, they argued that concurrent vascular defects in two independent vascular plexuses suggests the coexistence of both vascular and inflammatory etiologies in the pathogenesis of AMN.

Vaccines are one of the most effective ways to prevent infections. Over the last decade, mRNA technology has become a promising tool in vaccine development. These types of vaccines are mainly designed for cancer immunotherapy and prevention of infectious diseases, and are characteristically very stable. Spike antigens are encapsulated and have been shown in several clinical trials to have very good efficacy and safety profiles.^{4,17} However, it is also known that all vaccines can lead to various undesirable immunological events by causing abnormal activation of the innate and acquired immune system. Inflammation due to such immunological events can result from a component of the vaccine, a hypersensitivity reaction, or autoimmunity, as well as from the virus spike antigen, human adenovirus, or other viral antigens.¹⁸

We believe that our patient had a new AMN variant, type III (combined) AMN. The presence of diffuse PAMM in SD-OCT images was consisten with type I AMN, while the concurrent vascular flow defects in both the deep retinal capillary plexus and choriocapillaris on OCTA imaging were regarded as findings consistent with type II AMN. Due to the development of concurrent microvascular occlusions in capillary systems with different circulatory sources such as the retina and choroid, we think that the pathogenesis involved an immune response to virus antigens (i.e., inflammation associated with an antigenantibody reaction) affecting the capillary vascular endothelium, as previously described in people infected with COVID-19.¹⁹

Ethics

Peer-review: Externally peer reviewed.

Authorship Contributions

Data Collection or Processing: S.N., C.D., Literature Search: S.N., Writing: J.M.

Conflict of Interest: No conflict of interest was declared by the authors.

Financial Disclosure: The authors declared that this study received no financial support.

References

- Valenzuela DA, Groth S, Taubenslag KJ, Gangaputra S. Acute macular neuroretinopathy following Pfizer-BioNTech COVID-19 vaccination. Am J Ophthalmol Case Rep. 2021;24:101200.
- Silva LSCD, Finamor LPS, Andrade GC, Lima LH, Zett C, Muccioli C, Sarraf EP, Marinho PM, Peruchi J, Oliveira RDL, Giralt L, Charcan I, Fonollosa A, Diaz JD, Davis JL, Nascimento H, Belfort R Jr. Vascular retinal findings after COVID-19 vaccination in 11 cases: a coincidence or consequence? Arq Bras Oftalmol. 2022;85:158-165.
- Pichi F, Aljneibi S, Neri P, Hay S, Dackiw C, Ghazi NG. Association of Ocular Adverse Events With Inactivated COVID-19 Vaccination in Patients in Abu Dhabi. JAMA Ophthalmol. 2021;139:1131-1135.
- Maleki A, Look-Why S, Manhapra A, Foster CS. COVID- 19 recombinant mrna vaccines and serious ocular inflammatory side effects: real or coincidence? J Ophthalmic Vis Res. 2021;16:490-501.

- Vinzamuri S, Pradeep TG, Kotian R. Bilateral paracentral acute middle maculopathy and acute macular neuroretinopathy following COVID-19 vaccination. Indian J Ophthalmol. 2021;69:2862-2864.
- Ishibashi K, Yatsuka H, Haruta M, Kimoto K, Yoshida S, Kubota T. Branch Retinal Artery Occlusions, Paracentral Acute Middle Maculopathy and Acute Macular Neuroretinopathy After COVID-19 Vaccinations. Clin Ophthalmol. 2022;16:987-992.
- Eleiwa TK, Gaier ED, Haseeb A, ElSheikh RH, Sallam AB, Elhusseiny AM. Adverse Ocular Events following COVID-19 Vaccination. Inflamm Res. 2021;70;1005-1009.
- Dehghani A, Ghanbari H, Houshang-Jahromi MH, Pourazizi M. Paracentral acute middle maculopathy and COVID-19 vaccination: Causation versus coincidence finding. Clin Case Rep. 2022;10:e05578.
- Sarraf D, Rahimy E, Fawzi AA, Sohn E, Barbazetto I, Zacks DN, Mittra RA, Klancnik JM Jr, Mrejen S, Goldberg NR, Beardsley R, Sorenson JA, Freund KB. Paracentral acute middle maculopathy: a new variant of acute macular neuroretinopathy associated with retinal capillary ischemia. JAMA Ophthalmol. 2013;131:1275-1287.
- Moura-Coelho N, Gaspar T, Ferreira JT, Dutra-Medeiros M, Cunha JP. Paracentral acute middle maculopathy-review of the literature. Graefes Arch Clin Exp Ophthalmol. 2020;258:2583-2596.
- Chu S, Nesper PL, Soetikno BT, Bakri SJ, Fawzi AA. Projection-Resolved OCT Angiography of Microvascular Changes in Paracentral Acute Middle Maculopathy and Acute Macular Neuroretinopathy. Invest Ophthalmol Vis Sci. 2018;59:2913-2922.

- Gümüş G, Özçalışkan Ş, Alagöz N, Tülü Aygün B, Alagöz C, Artunay Ö. Paracentral acute middle maculopathy associated with different clinical entities: A case series. Eur Arch Med Res. 2021;37:278-284.
- Iafe NA, Onclinx T, Tsui I, Sarraf D. Paracentral acute middle maculopathy and deep retinal capillary plexus infarction secondary to reperfused central retinal artery occlusion. Retin Cases Brief Rep. 2017;11(Suppl 1):90-93.
- Casalino G, Arrigo A, Romano F, Munk MR, Bandello F, Parodi MB. Acute macular neuroretinopathy: pathogenetic insights from optical coherence tomography angiography. Br J Ophthalmol. 2019;103:410-414.
- Lee SY, Cheng JL, Gehrs KM, Folk JC, Sohn EH, Russell SR, Guo Z, Abràmoff MD, Han IC. Choroidal Features of Acute Macular Neuroretinopathy via Optical Coherence Tomography Angiography and Correlation With Serial Multimodal Imaging. JAMA Ophthalmol. 2017;135:1177-1183.
- Hwang CK, Sen HN. Concurrent vascular flow defects at the deep capillary plexus and choriocapillaris layers in acute macular neuroretinopathy on multimodal imaging: A case series. Am J Ophthalmol Case Rep. 2020;20:100866.
- Jampol LM, Tauscher R, Schwarz HP. COVID-19, COVID-19 Vaccinations, and Subsequent Abnormalities in the Retina: Causation or Coincidence? JAMA Ophthalmol. 2021;139:1135-1136.
- Cheng JY, Margo CE. Ocular adverse events following vaccination: overview and update. Surv Ophthalmol. 2022;67:293-306.
- Becker RC. COVID-19-associated vasculitis and vasculopathy. J Thromb Thrombolysis. 2020;50:499-511.